

V. Salil Upasani, MD Assistant Clinical Professor Department of Orthopedic Surgery University of California San Diego Rady Children's Hospital San Diego

Disclosures









For the sixth consecutive year, U.S. News & World Report ranks our Orthopedics program among the nation's best in its "Best Children's Hospitals" edition. We're #3 in the country!



Take Home Points

- 1. Developmental dysplasia of the hip is not an emergency.
- 2. Slipped capital femoral epiphysis should be diagnosed and referred in an emergent fashion.
- 3. Back pain and anterior knee pain are common in adolescents and should be treated with stretching and sports modification.
- 4. Lower extremity alignment differences are a normal part of growing up.



An 8-month old male presents as a referral for asymmetric thigh folds. Based on the radiographic findings, which of the following physical exam findings is most likely to be present?

- 1. Positive Barlow
- 2. Positive Ortolani
- 3. Positive Gower sign
- 4. Limited hip abduction
- 5. Ipsilateral clubfoot

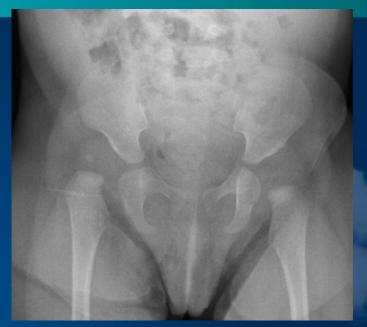





An 8-month old male presents as a referral for asymmetric thigh folds. Based on the radiographic findings, which of the following physical exam findings is most likely to be present?

- 1. Positive Barlow
- 2. Positive Ortolani
- 3. Positive Gower sign
- 4. Limited hip abduction
- 5. Ipsilateral clubfoot

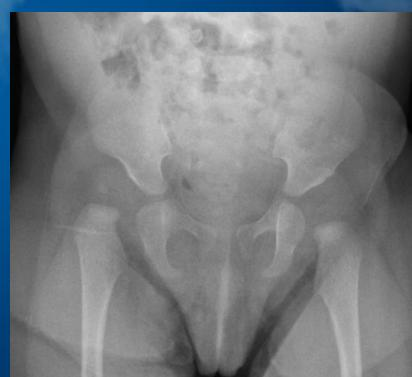



Developmental Dysplasia of the Hip

Spectrum of disease

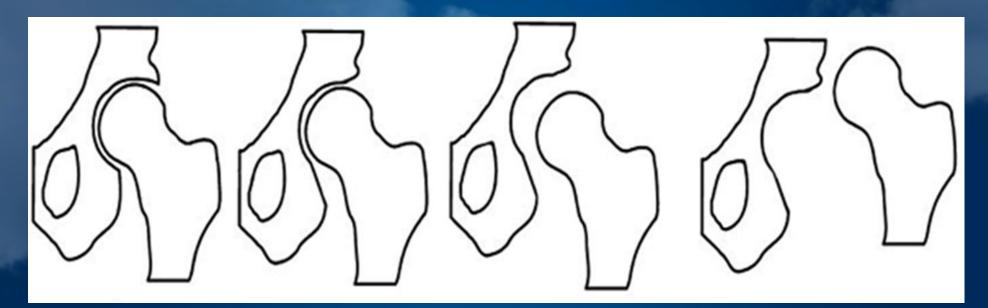

Dysplasia \rightarrow Subluxation \rightarrow Dislocation



Instability

- 2 types:
 - "Macro": with passive manipulation (Ortolani and Barlow)
 - "Micro": sub-clinical shearing often present older patients with dysplasia

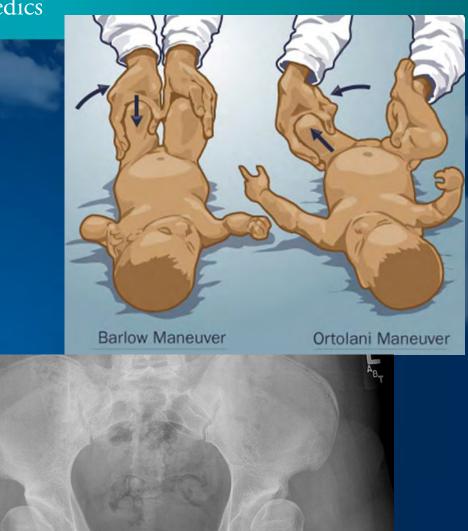



Diagnosing DDH in Infancy

- Clinical / physical exam: the **old** gold standard
 - Evocative tests
 - Ortolani-test to reduce "OKAY!"
 - Barlow-test to dislocate "<u>BAD</u>!"
 - Instability/telescoping
 - Asymmetry: thigh folds, abduction, etc
- Ultrasound: <u>the new gold standard</u>
 - More sensitive than PE or XR till ~6 mo of age
- Radiography
 - More sensitive than US after ~6 mo of age



Simplified Treatment for DDH

- Birth to 18 months of age:
 Pavlik harness
- 18 months to 5 years of age:
 —Observation / Surgery
- 5 years to maturity (arthritis):
 - Surgical correction / hip preservation

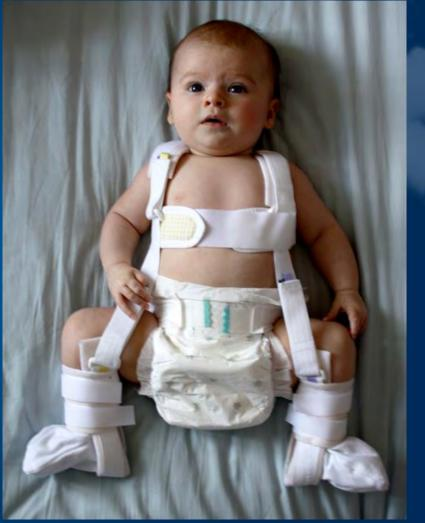



When to refer?

- Risk factors / Family history
- Instability on physical exam
 - Most "clicks" are NOT evidence of instability
- OK to be seen around 4-6 weeks of age
 - In clinic ultrasound and dynamic evaluation
- Reassure parents of treatment success and natural history



A 12-year old male reports a 6-week history of left knee pain and limp. He denies any history of trauma or fever. Examination reveals full knee range of motion with no effusion. He stands with his foot externally rotated and he has diminished hip internal rotation. What is the most appropriate management?

- 1. Knee radiographs
- 2. Hip radiographs
- 3. RICE (rest, ice, compression, elevation)
- 4. Bed rest
- 5. Referral to physical therapy

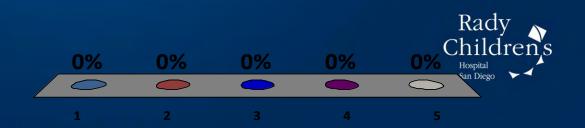

A 12-year old male reports a 6-week history of left knee pain and limp. He denies any history of trauma or fever. Examination reveals full knee range of motion with no effusion. He stands with his foot externally rotated and he has diminished hip internal rotation. What is the most appropriate management?

1- Knee radiographs
 2- Hip radiographs
 3- RICE (rest, ice, compression, elevation)
 4- Bed rest
 5- Referral to physical therapy



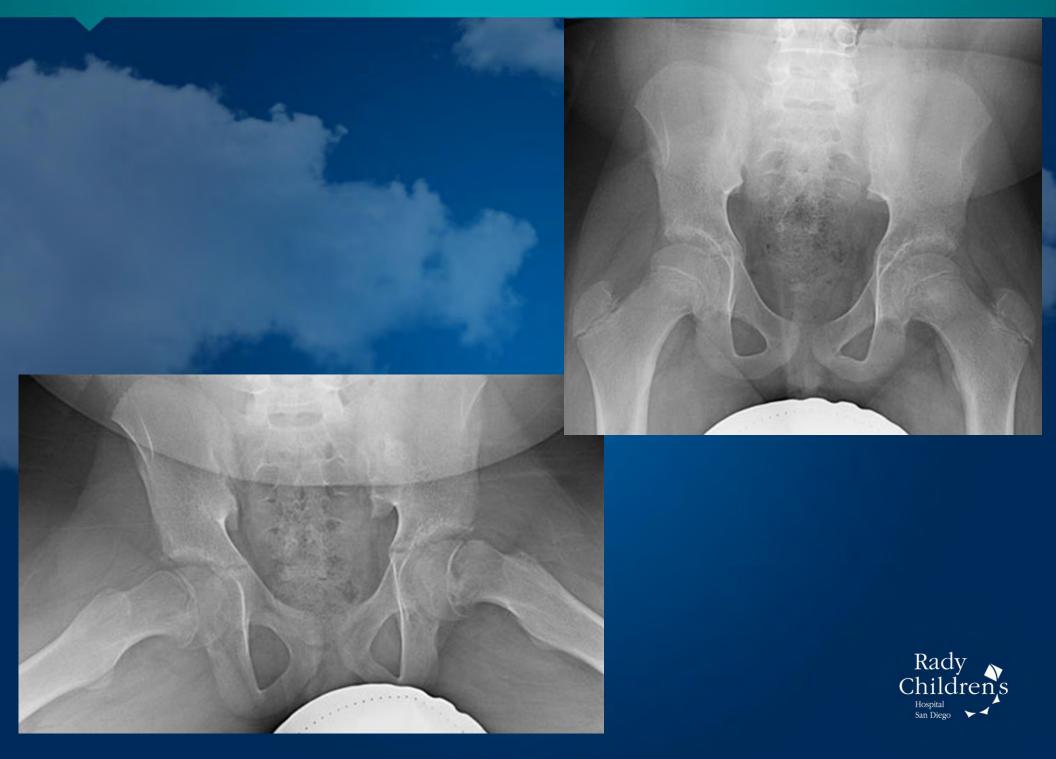

Slipped Capital Femoral Epiphysis-Clinical Presentation

- Painful limp
 - Hip pain absent in up to 50%
 - Pain localized to knee and/or distal thigh in 23-46% (obturator nerve)
 - Usually can bear weight
 - Many with history of mild trauma that they believe to be cause (groin sprain etc.)
- Gait abnormalities antalgic / trendelenberg / external FPA
- Range of motion
 - Loss of internal rotation / Obligate external rotation

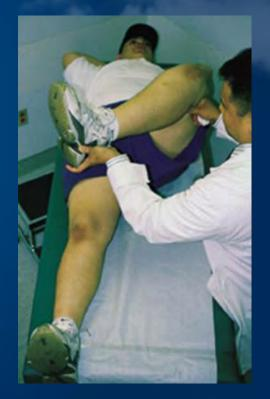



Initial recognition is a problem!

SCFE: Initial Treatment by Local Physician (Cowell, Clin. Orth. 48:89-94, 1966) 50% Referred to orthopaedist for definitive therapy 17% No x-ray or therapy 13% Treatment for "knee problem" 10% Knee x-ray ordered 4% Repeat knee x-ray ordered 10% Treated with crutches Hip x-ray done, but diagnosis 6% NOT made 4% Pain medication only



Initial recognition continues to be a problem!

Delay in Diagnosis of Slipped Capital Femoral Epiphysis

Mininder S. Kocher, MD, MPH*; Julius A. Bishop, AB‡; Bryce Weed, AB§; M. Timothy Hresko, MD*; Michael B. Millis, MD*; Young Jo Kim, MD, PhD*; and James R. Kasser, MD*

- Reviewed 196 SCFE patients at CHB
- Median delay in diagnosis: 18 wks
- 9.5 wk median delay for acute on chronic unstable SCFE
 - Median duration of unstable status: 2 wks
- Relationship between delayed diagnosis and slip severity:



<30°: 10wks, 30-50°: 14.4wks, >50°: 20.6wks

Adolescent Back Pain

Traditional view:

- Children don't get back pain
- Back pain is an indicator of a pathologic process and needs to be worked up

Current view:

- Back pain is very prevalent
- Often due to a benign process / muscular etiology



Prevalence Studies

Jones GT, Macfarlane GJ: Epidemiology of low back pain in children and adolescents. [Review] [47 refs]. Archives of Disease in Childhood 2005, 90(3):312-6.

1 year prevalence rates: 7-58%

Smith DR, Leggat PA: Back pain in the young: a review of studies conducted among school children and university students. *Current Pediatric Reviews* 2007, 3:69-77.

Lifetime prevalence: 70-80% by age 20

BMC Musculoskelet Disord. 2011 May 16;12:98.

Prevalence and tracking of back pain from childhood to adolescence.

Kjaer P, Wedderkopp N, Korsholm L, Leboeuf-Yde C.

- Longitudinal cohort study of 771 children
- Prevalence back pain: Age 9: 33%, Age 13: 28%, Age 15: 48%



Symptoms of significance

- Constant pain or night pain, systemic symptoms
 infection or tumor
- Activity-related pain with athletics
 - stress fracture, spondylolysis
- Morning pain improved with activity
 - spondyloarthropathy
- Radicular pain
 - pain in leg or root distribution



Common Physical Exam Findings

- Paraspinal muscle spasms
- Tight hamstrings with decreased popliteal angle
- Tenderness along trapezius or periscapular stabilizers



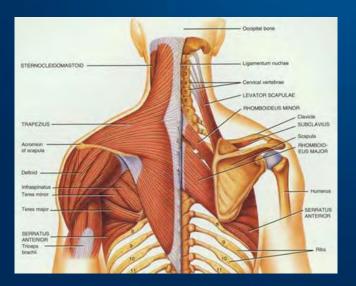

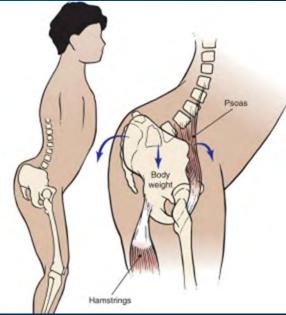



Concerning Physical Exam Findings

- Neurologic deficits
- Asymmetric reflexes
- Radiculopathy
- Mid-line tenderness to palpation
- Rotational abnormalities on forward bend

- Clonus / Babinski
- Pain with hyperextension
- Cavus foot deformity
- Ataxia, gait disturbance
- Skin abnormalities / spinal dysraphism



Adolescent Anterior Knee Pain

Lateral Knee Pain 1. IT Band Syndrome

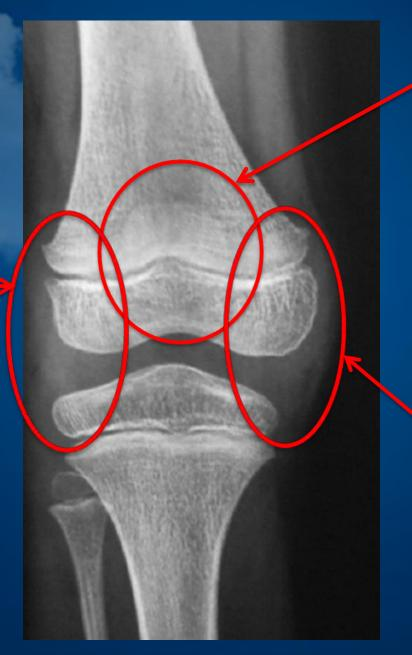

Anterior Knee Pain1. Patellofemoral2. Jumper's knee3. OS/SLJ

Medial Knee Pain 1. Plica pain



Overuse Injuries

Why is it happening more often?

- Younger age kids specializing in specific sports
- Intense year round competition and practice
- Growing bodies more susceptible to injury
- Parental and coaching pressure and unrealistic expectations
- Super competitive youth sports culture



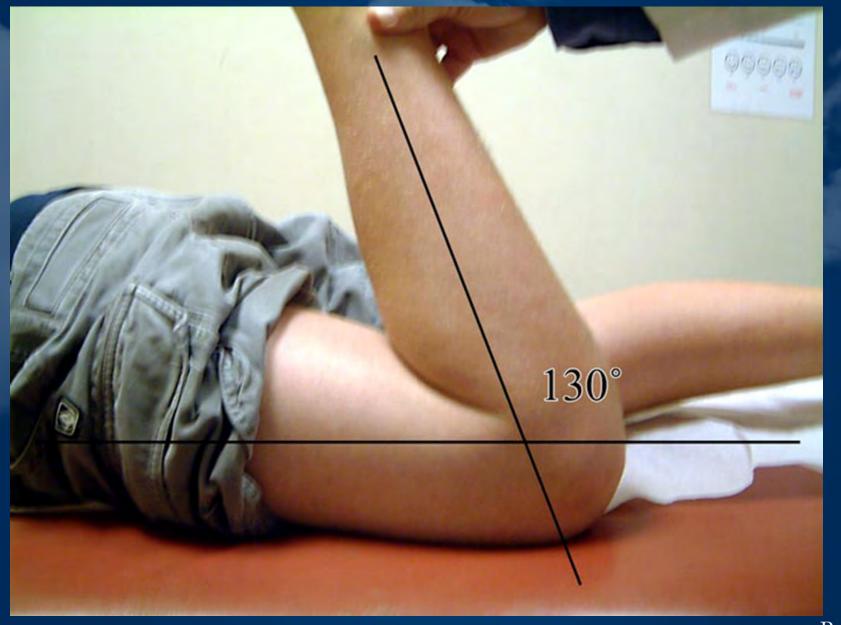



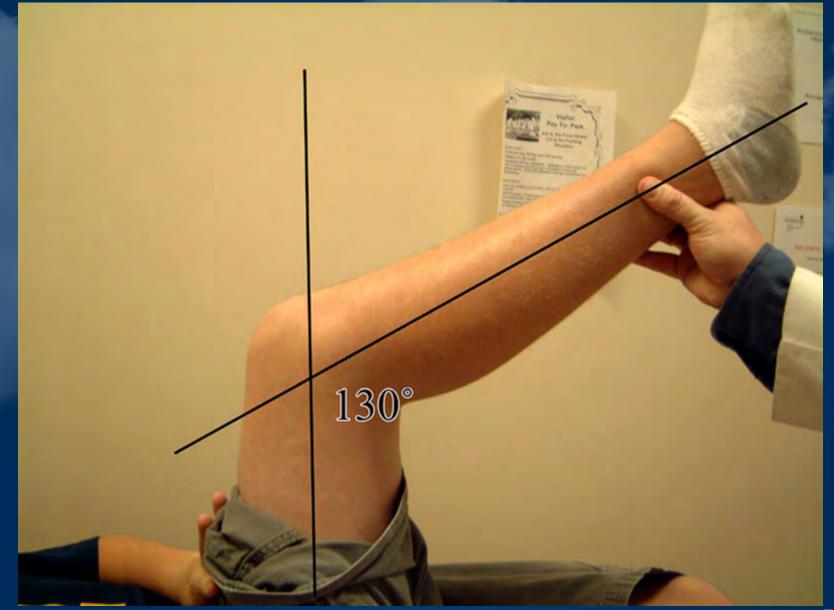



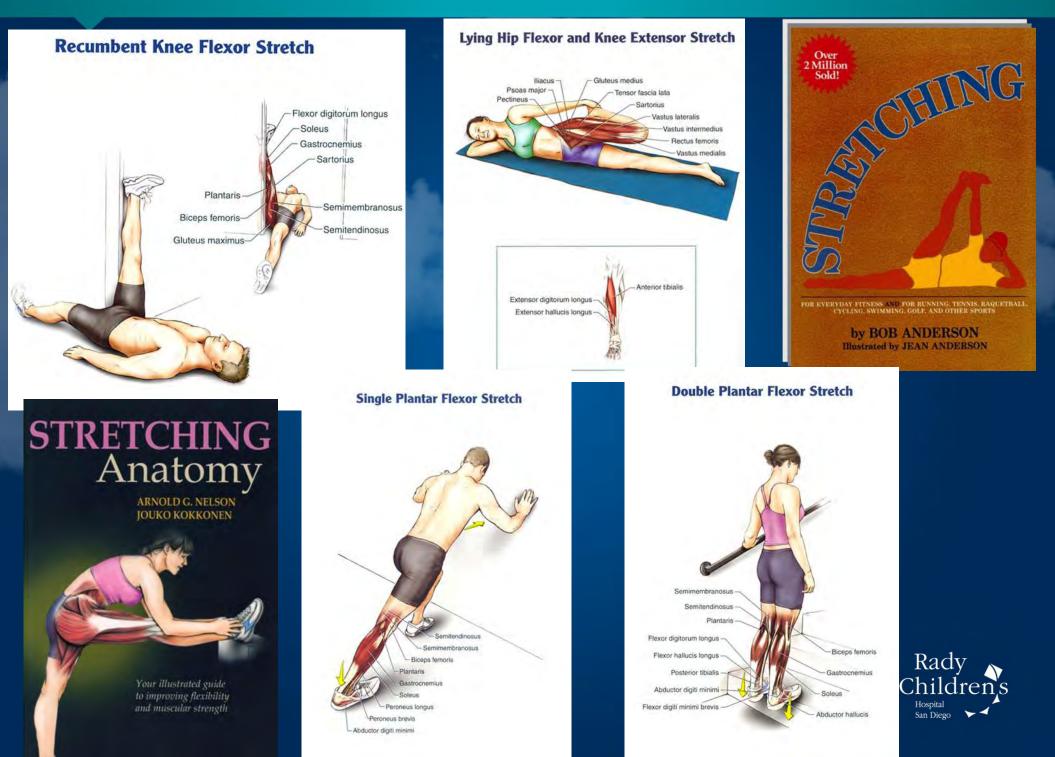

Overuse: Prevention Strategies

- Pre-season conditioning and training 6 – 8 weeks prior to season
 - Work on improving strength, flexibility and endurance
- Resistance training in adolescence improves neuromuscular function
 - Cross training
 - Light weights, high reps
- Warm up and cool down properly before and after activity

- Avoid playing for multiple teams at same time
- 3-4 months of rest from same sport/year
- 10% Rule: Never increase training program variables by more than 10% per week



3-year-old boy presents for limb alignment abnormality. He started to walk at age 10 months and has a gait that is appropriate for his age. His height is in the 40th percentile for his age. Management should consist of:

- 1. Orthopedic Surgery consult
- 2. AP and lateral knee radiographs
- Observation and clinical follow-up
- 4. Blood serum levels for calcium, phosphate, BUN and creatine
- 5. 24-hr urine collection for vitamin D metabolites

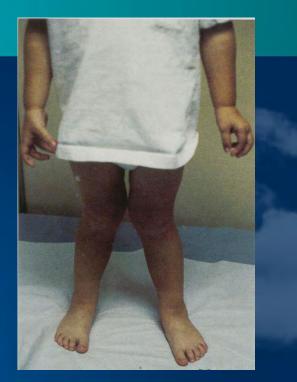

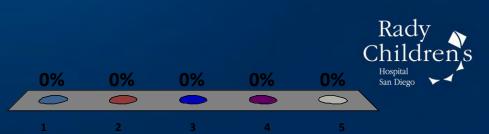

3-year-old boy presents for limb alignment abnormality. He started to walk at age 10 months and has a gait that is appropriate for his age. His height is in the 40th percentile for his age. Management should consist of:

 Orthopedic Surgery consult
 AP and lateral knee radiographs
 Observation and clinical follow-up

4. Blood serum levels for calcium, phosphate, BUN and creatine5. 24-hr urine collection for vitamin D metabolites

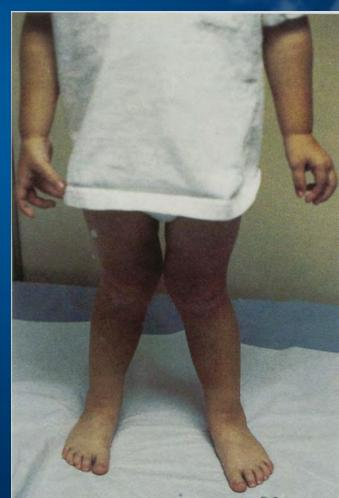



Limb Length Discrepancy

- Epidemiology:
 - In army recruits, it was found up to 50% had a limb length discrepancy (LLD) of up to 1 cm
 - Gait studies: pattern is not altered in LLD < 2 cm
 - No long term implications
 - Confused for scoliosis

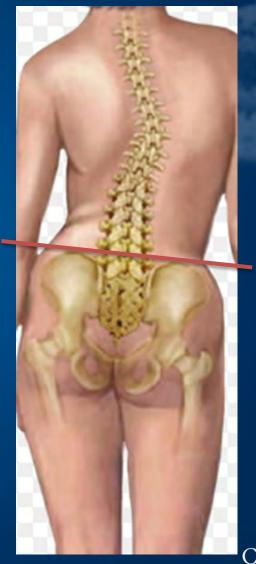

Rad

Scoliosis due to LLD





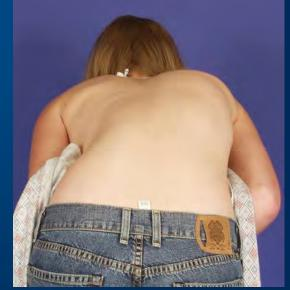



Coronal Plane Alignment

- Examine supine with limbs out straight
 - Neutral alignment when medial malleolar just touch AND medial femoral condyles just touch
 - Genu varum = medial malleolar touch, space between knees
 - Genu valgum = medial femoral condyles touch and space between ankles
 - Up to 8 cm of intermalleolar distance is normal at age 3-4 years

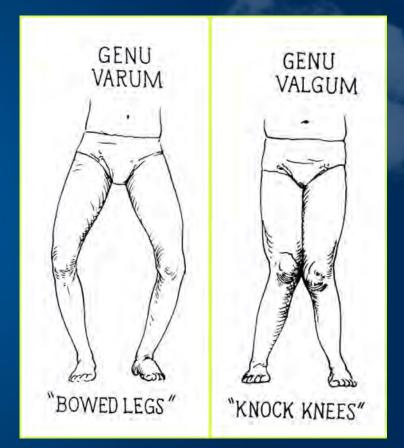



Genu Varum and Valgum

- Normal tibial femoral angle
 - Newborn= 10-15^o varus
 - 2 years = neutral alignment
 - 3-4 years = 10-15^o valgus
 - Gradual resolution over years to adult valgus of usually 7-8^o

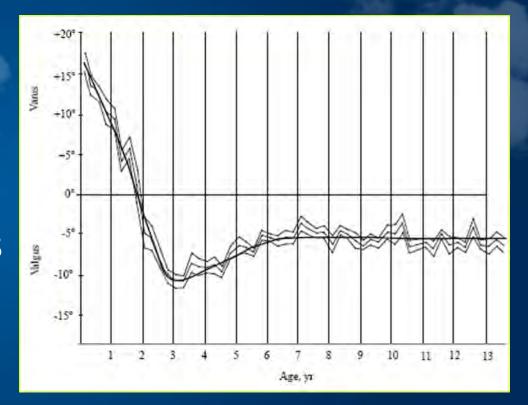



Rotational Alignment

- Intrauterine molding causes
 - External rotation of the hip
 - Despite high degree of femoral anteversion
 - Internal rotation of the tibia
 - Variable positioning of the foot (usually flexible)

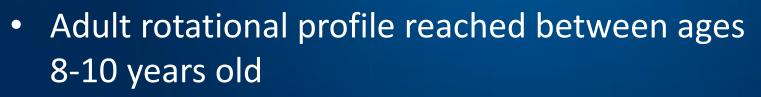

- Tibia externally rotates 15 degrees
- Femoral anteversion decreases on average
 25 degrees

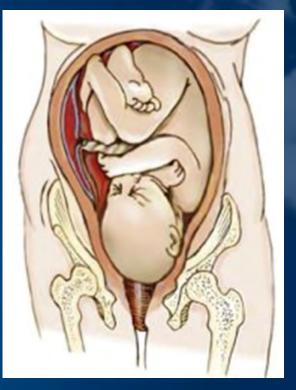



Take Home Points

- 1. Developmental dysplasia of the hip is not an emergency.
- 2. Slipped capital femoral epiphysis should be diagnosed and referred in an emergent fashion.
- 3. Back pain and anterior knee pain are common in adolescents and should be treated with stretching and sports modification.
- 4. Lower extremity alignment differences are a normal part of growing up.



Thank You!

V. Salil Upasani, MD 3030 Children's Way, Suite 410 San Diego, CA 92123

858-966-6789 vupasani@rchsd.org

